

fig. 1A

fig. 1B

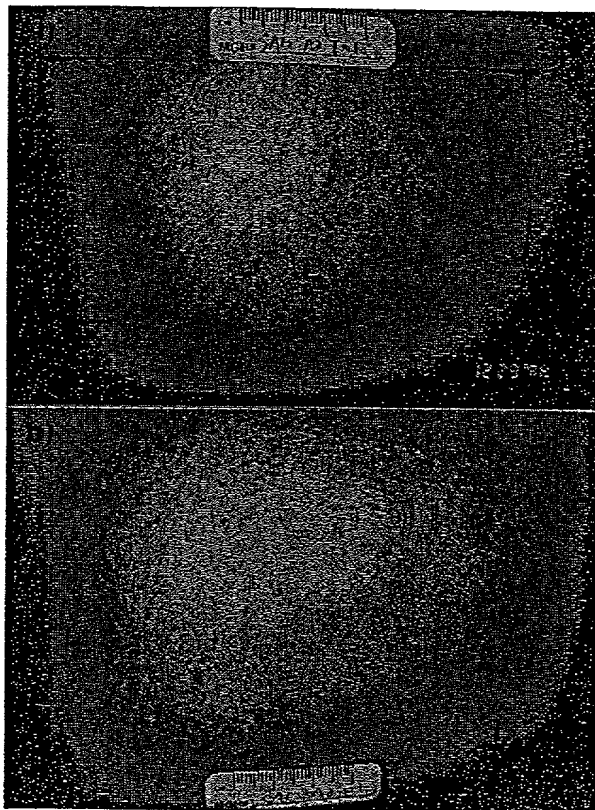

Figure 1. Transient acneiform eruption caused by a single PDT treatment. (A) Baseline; (B) one week post-treatment.



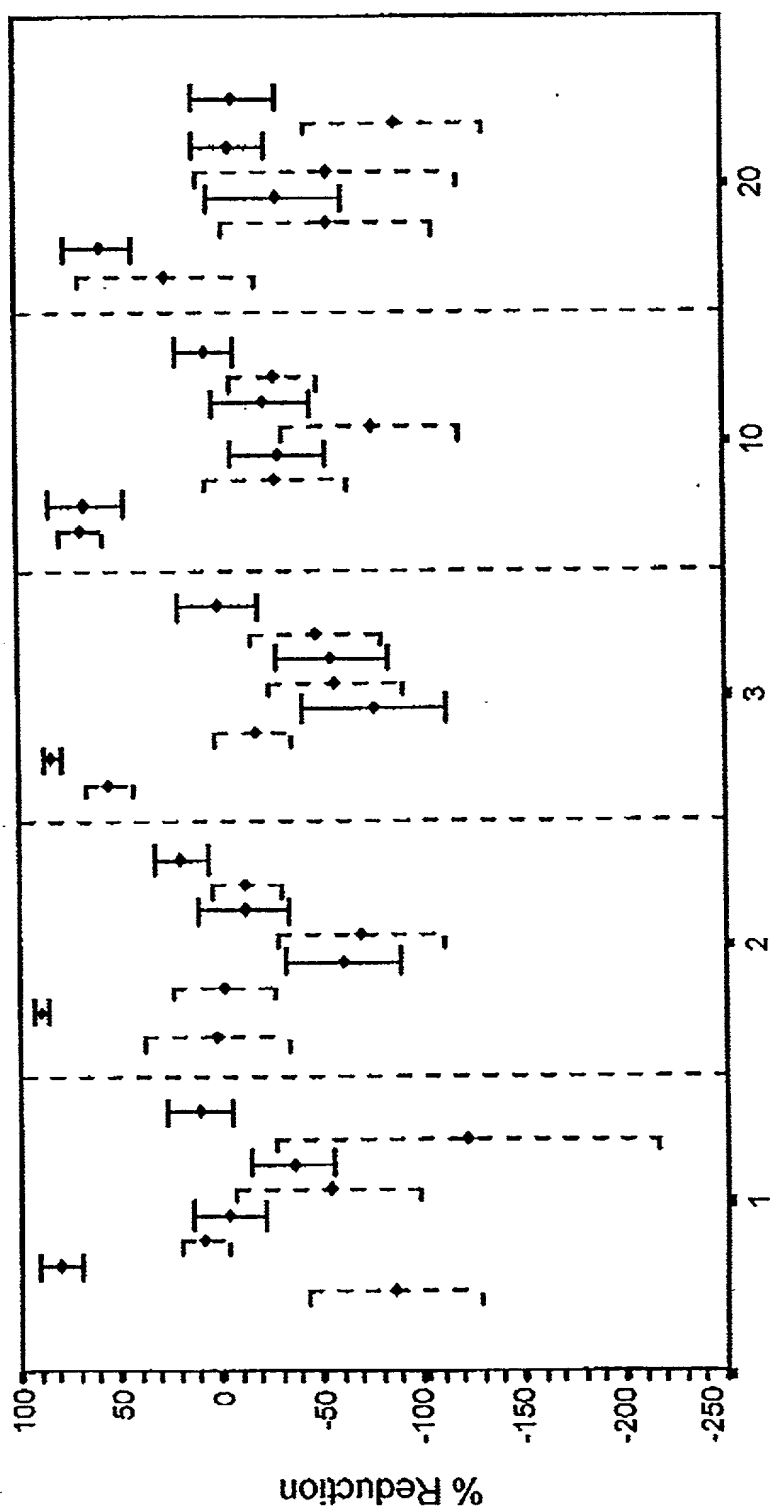

Follow-up visit (week)

----- = Single treatment group, ____ = Multiple treatment group

Fig. 2A

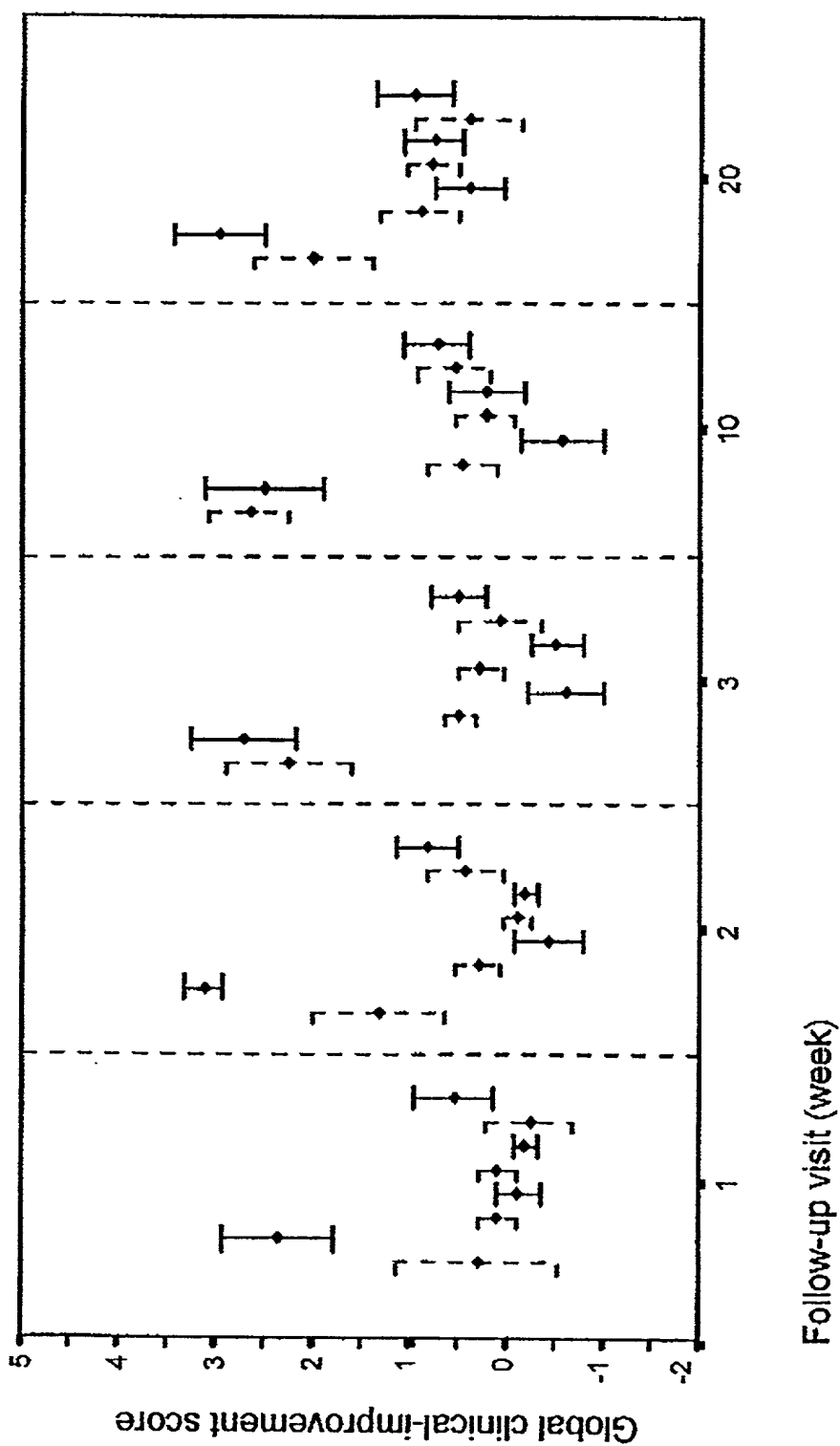

Fig. 2B



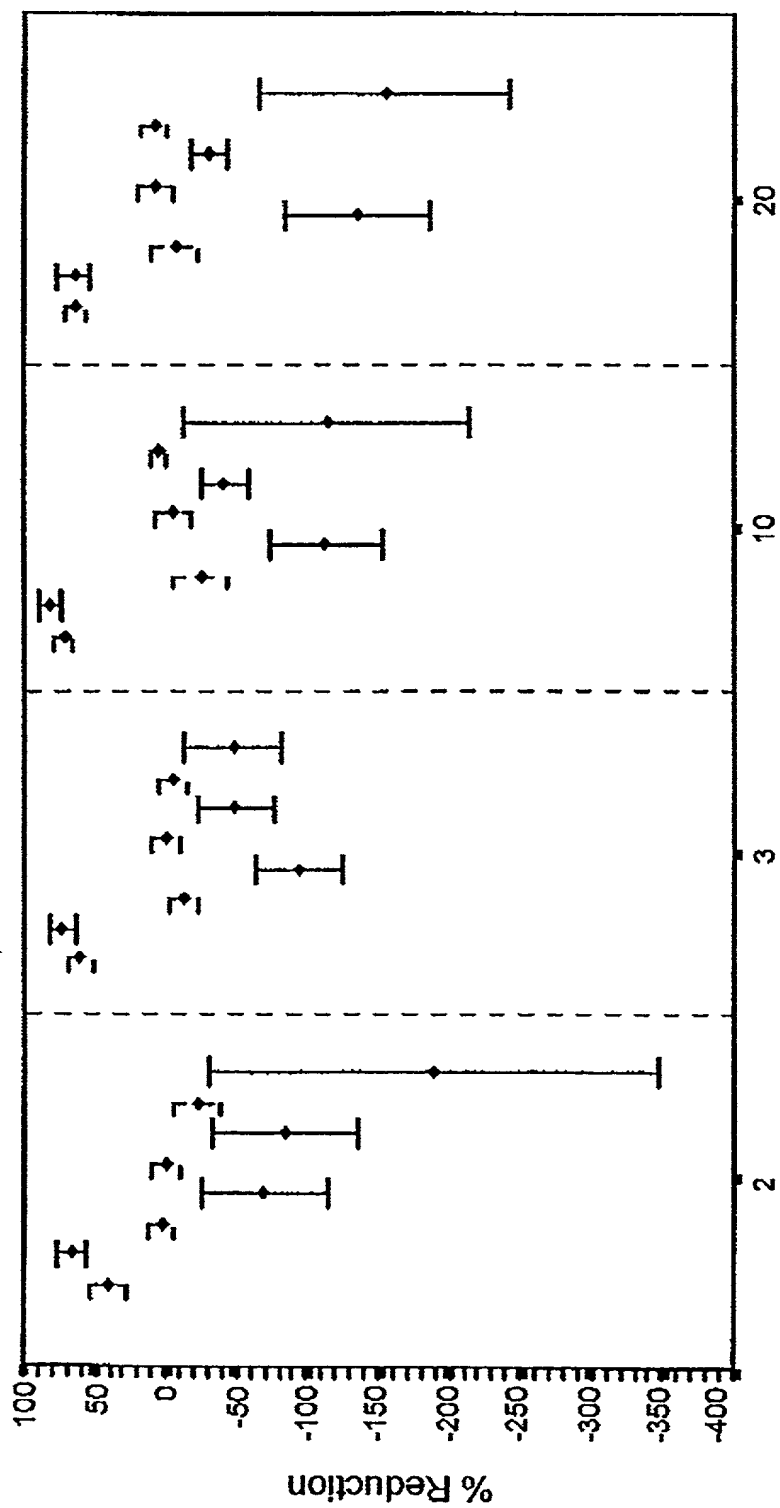

Follow-up visit (week)

----- = Single treatment group, ____ = Multiple treatment group

fig. 2c



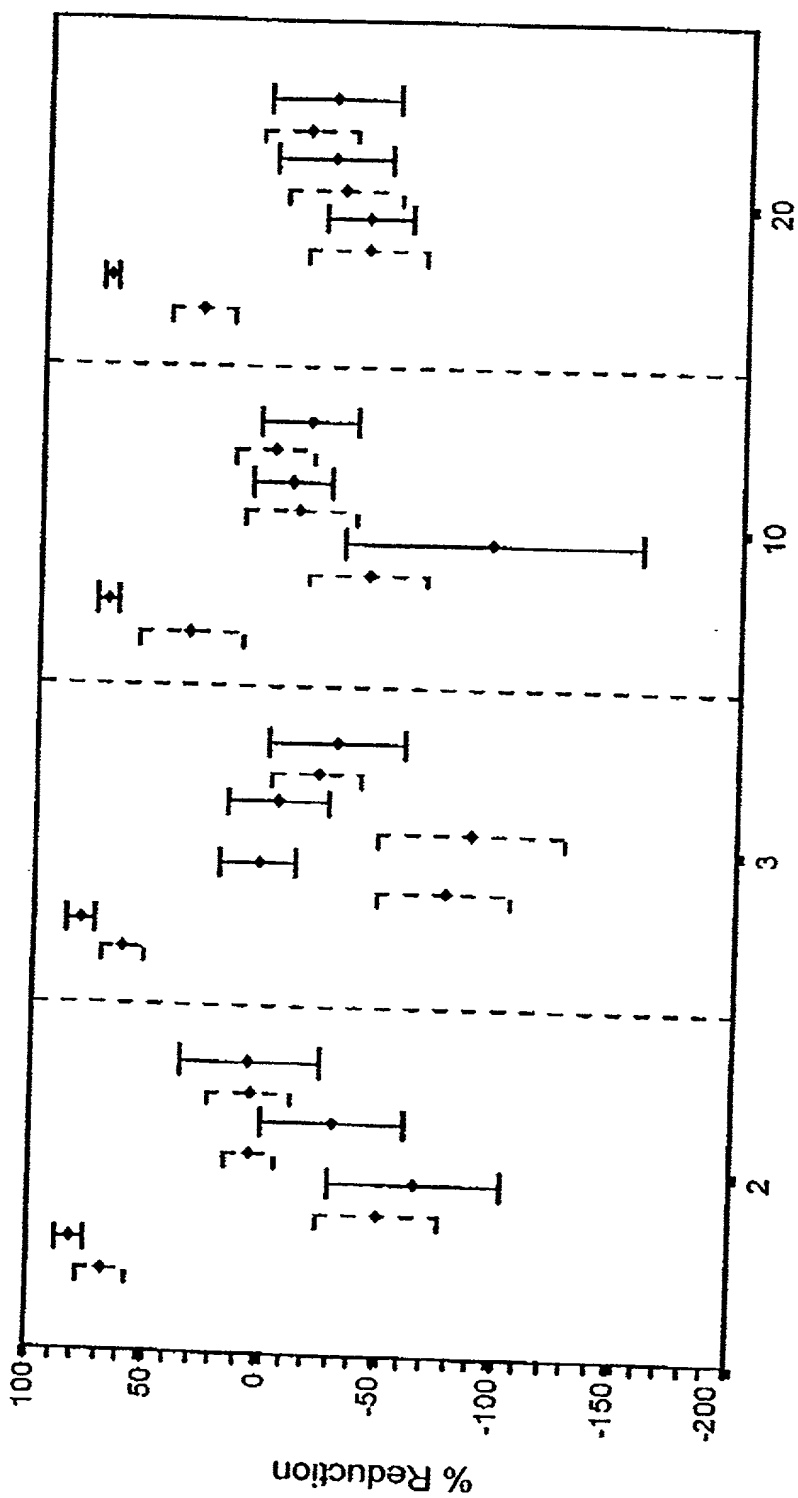

Follow-up visit (week)

----- = Single treatment group, _____ = Multiple treatment group

Fig. 2D

101537-28

Fig. 3A

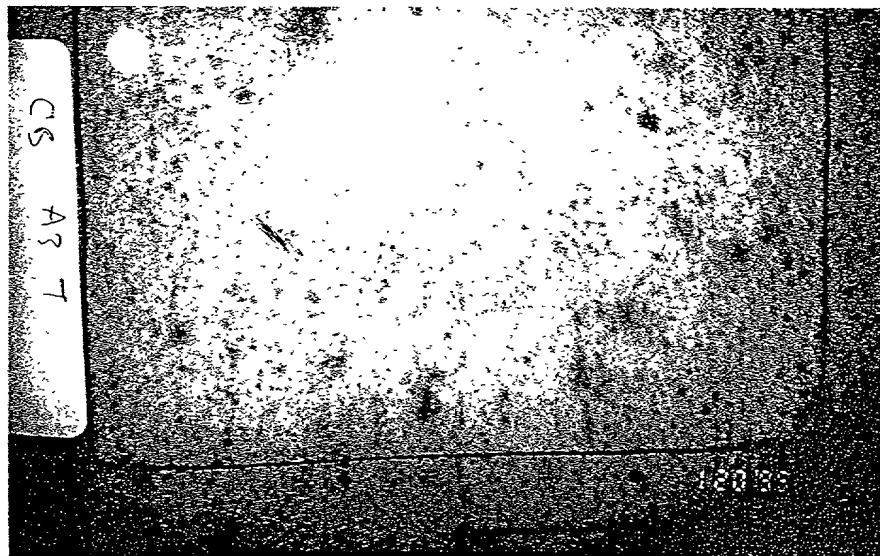

Fig. 3B

Fig. 3C

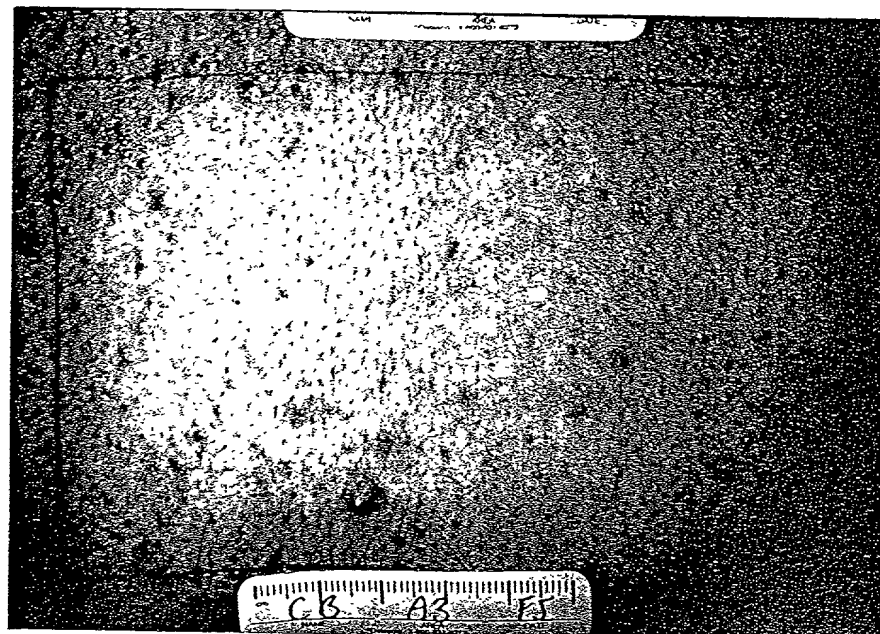

Fig 3D

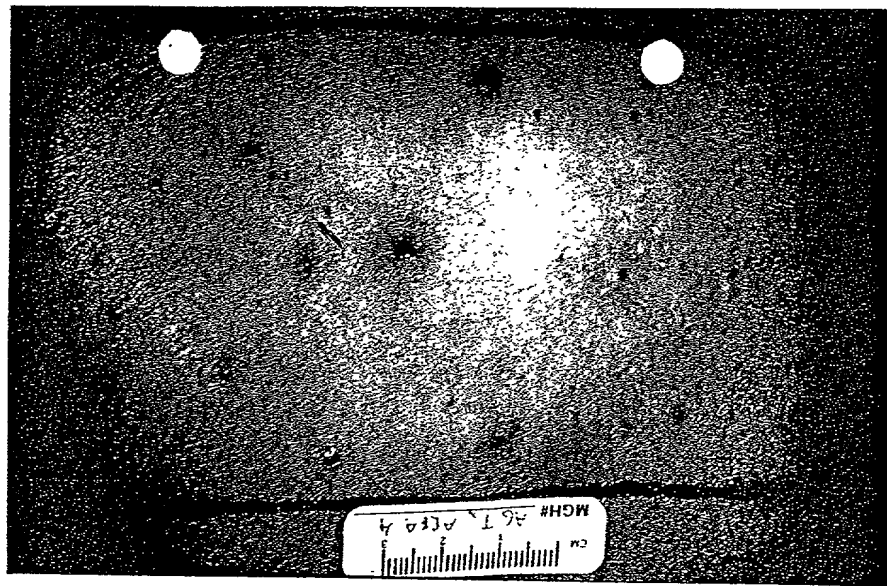

Fig 3E

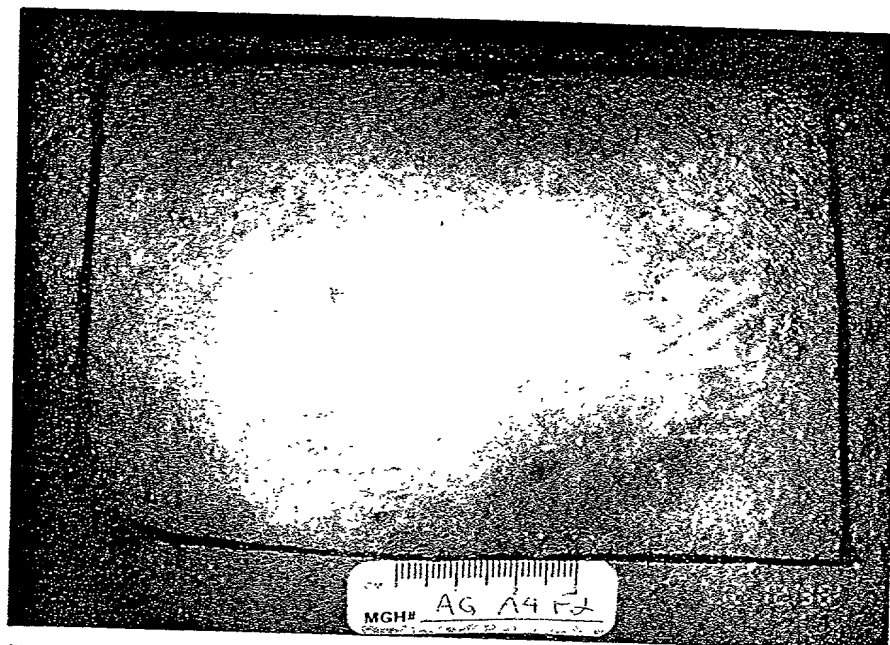

Fig 3F



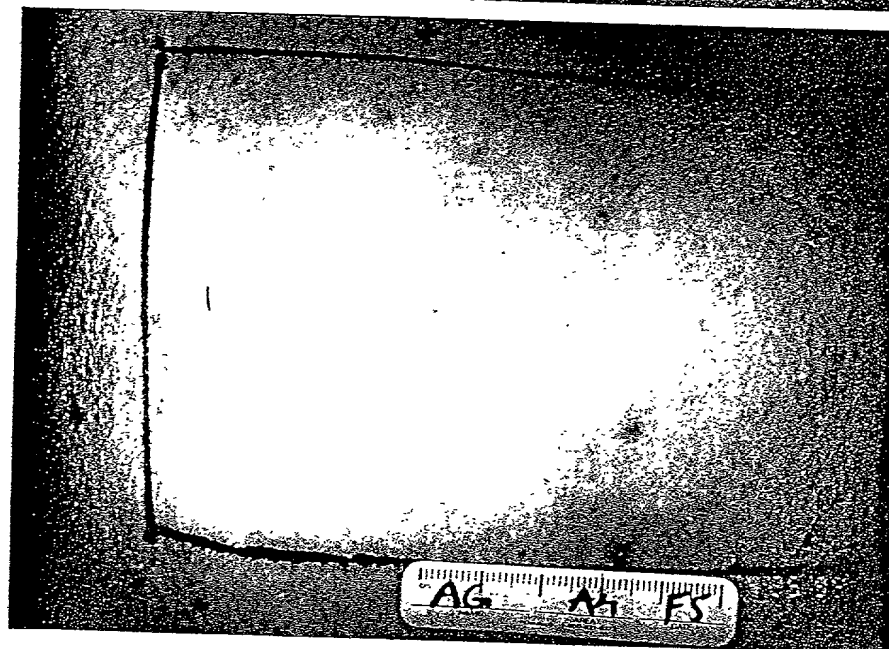

fig. 4

Figure 4. Fluorescence of porphyrin from bacteria in follicles (red dots) decrease after a single PDT. Photographs were taken as described at baseline (A), week 3 (B), and week 20 (C) post-PDT.

Fig. 5



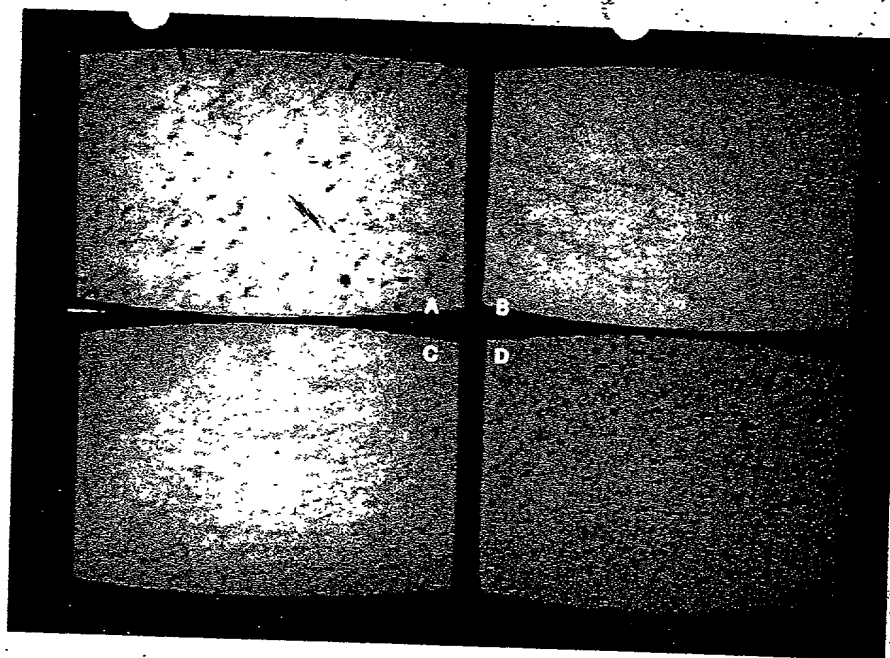

fig. 6

101537-28

Fig. 7A

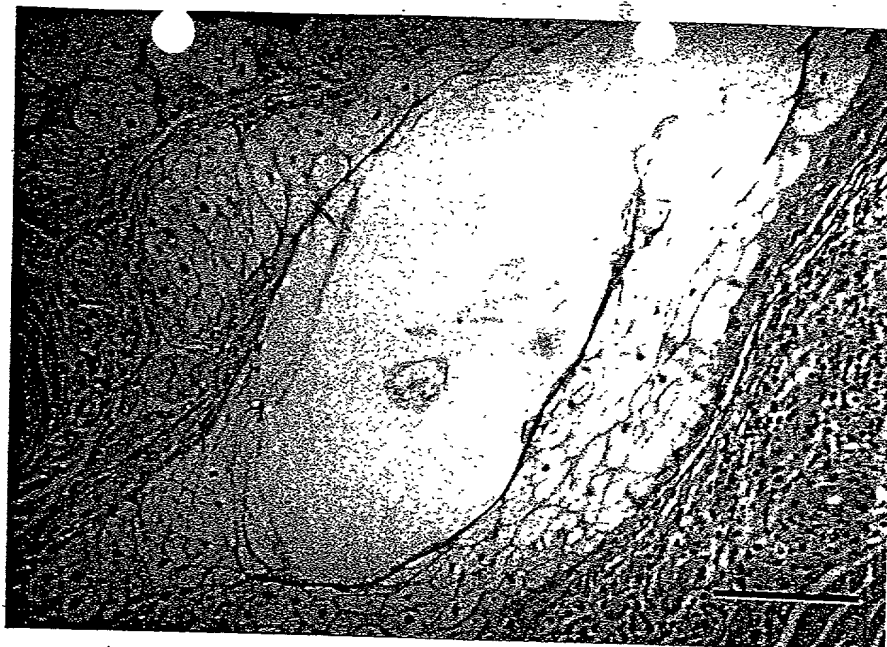

Fig. 7B

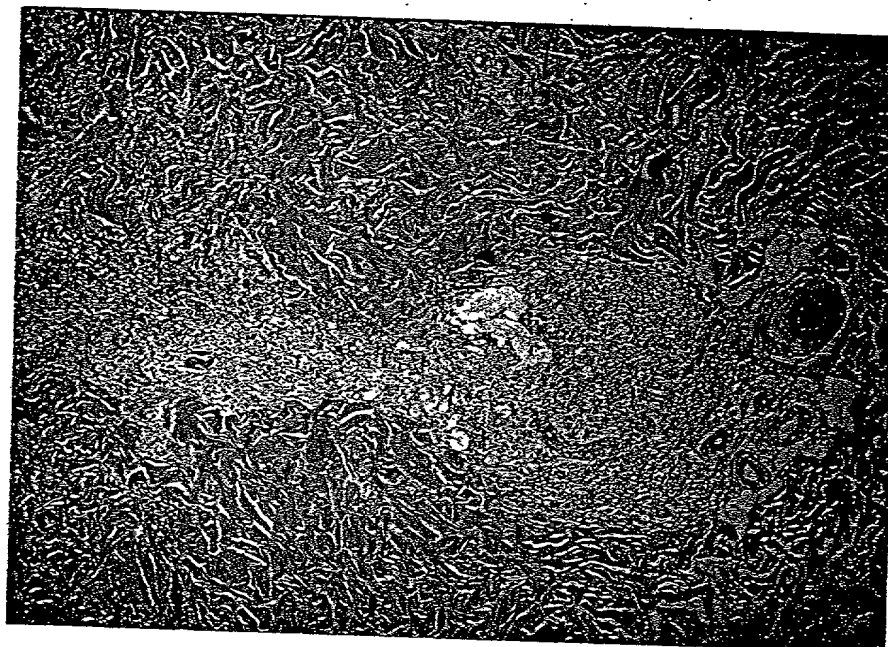

Fig. 8A



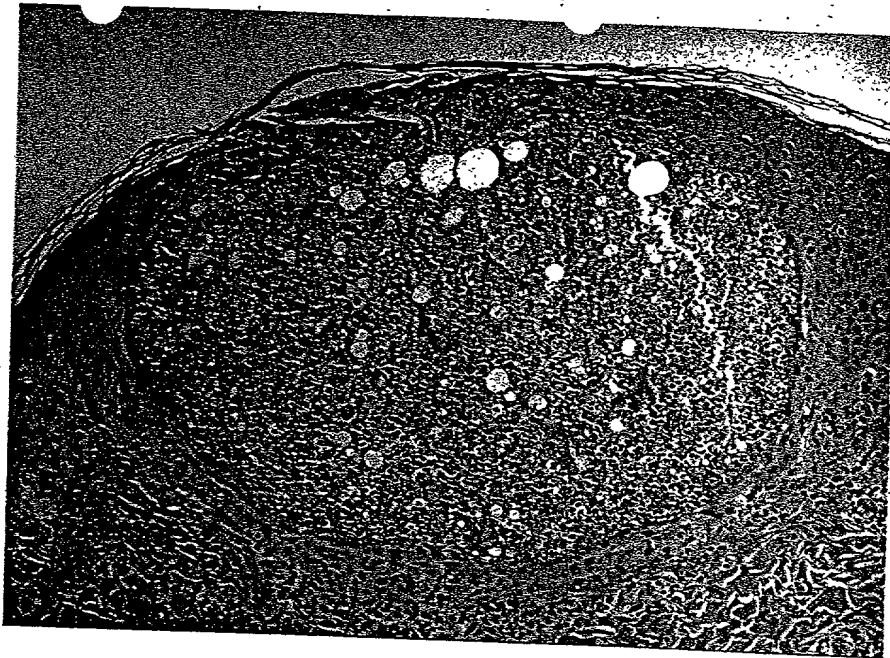

Fig. 8B

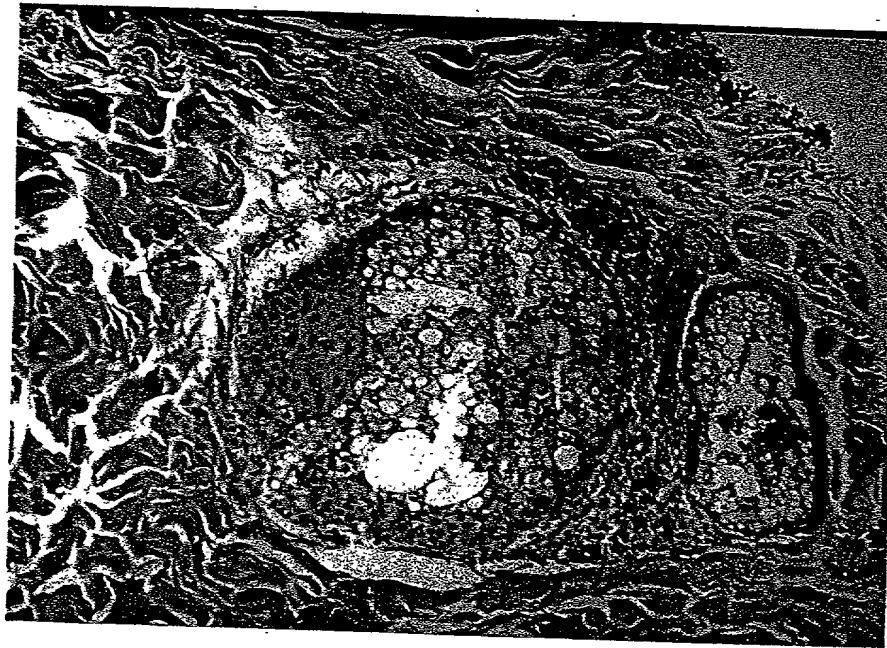

Fig. 9

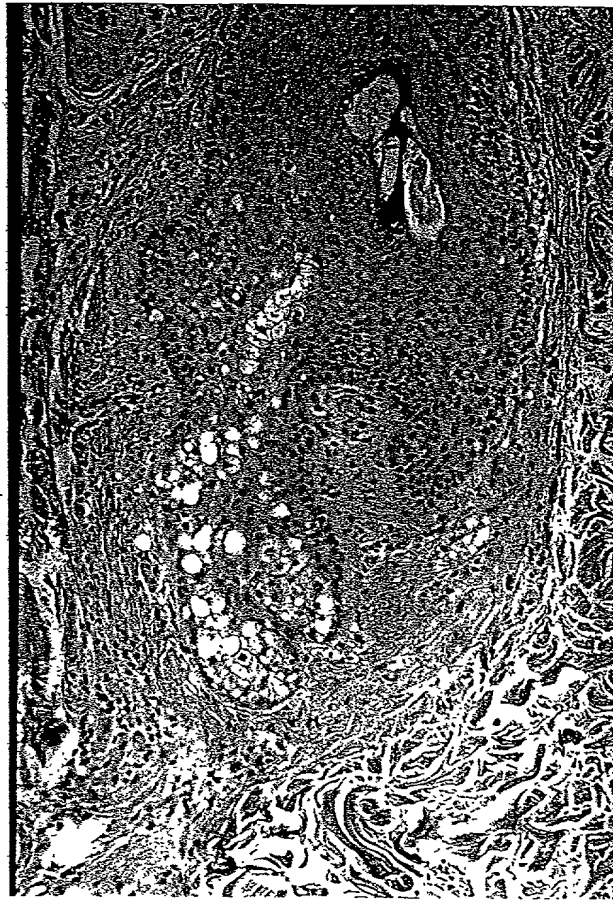

Fig. 10A

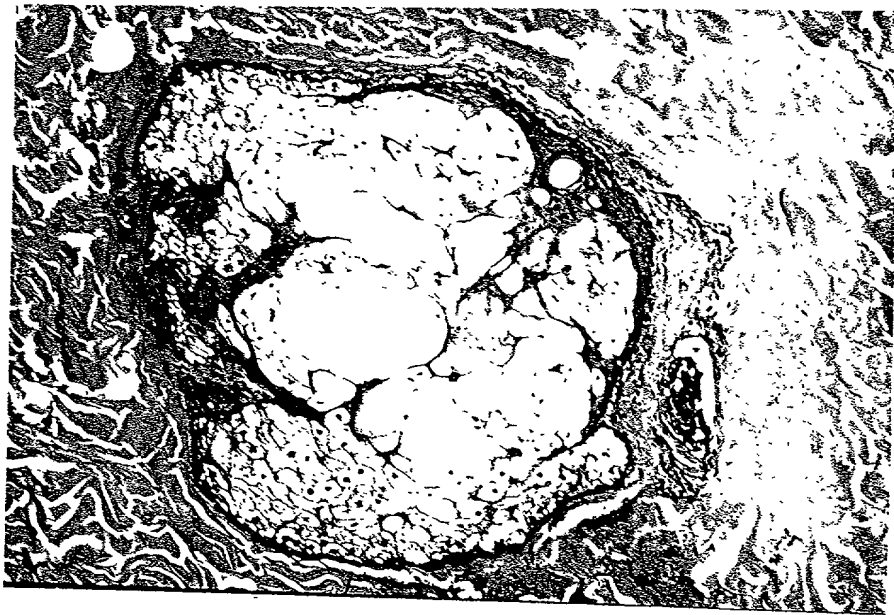

Fig. 10B

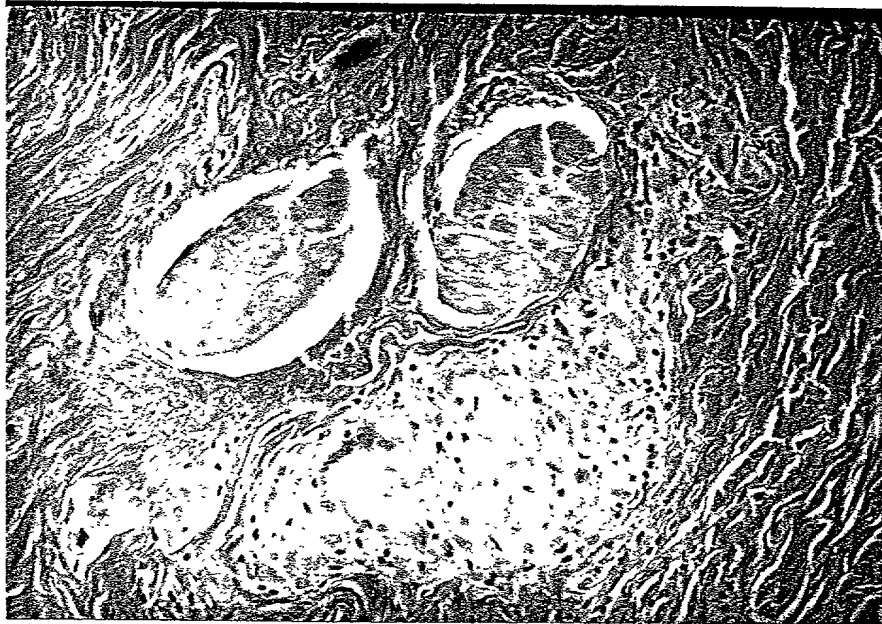

Fig. 10C



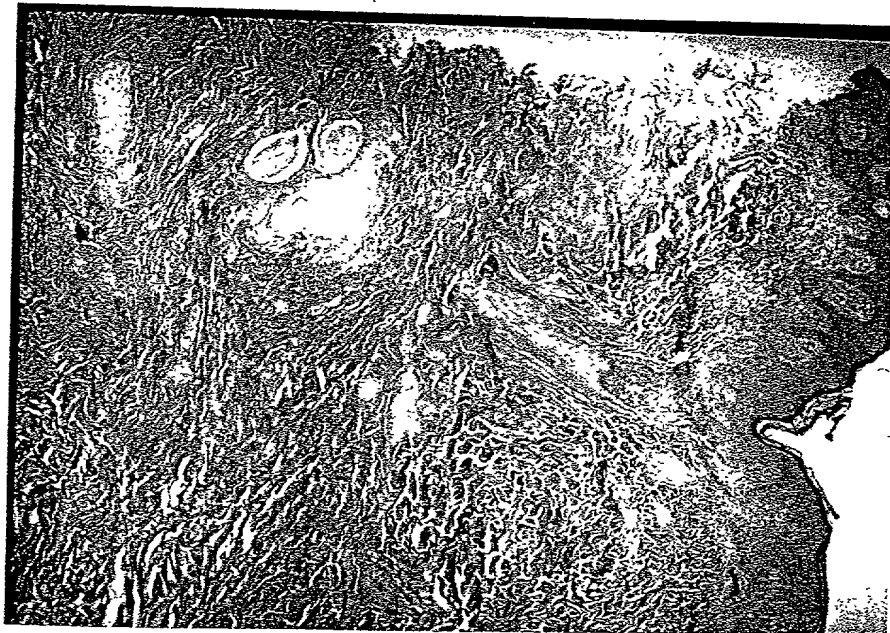

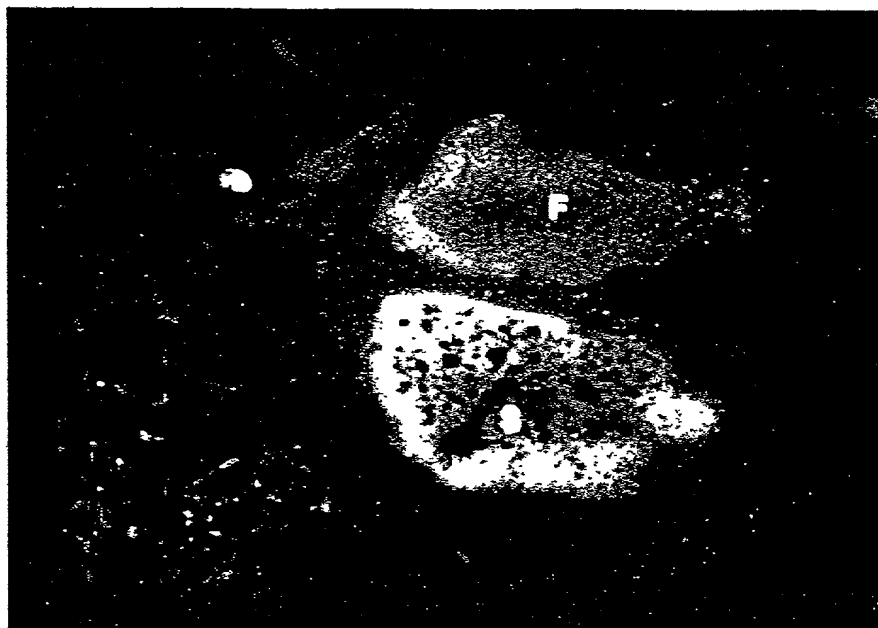

Fig. 11

Fig. 12